Remember To Drink cold Bear



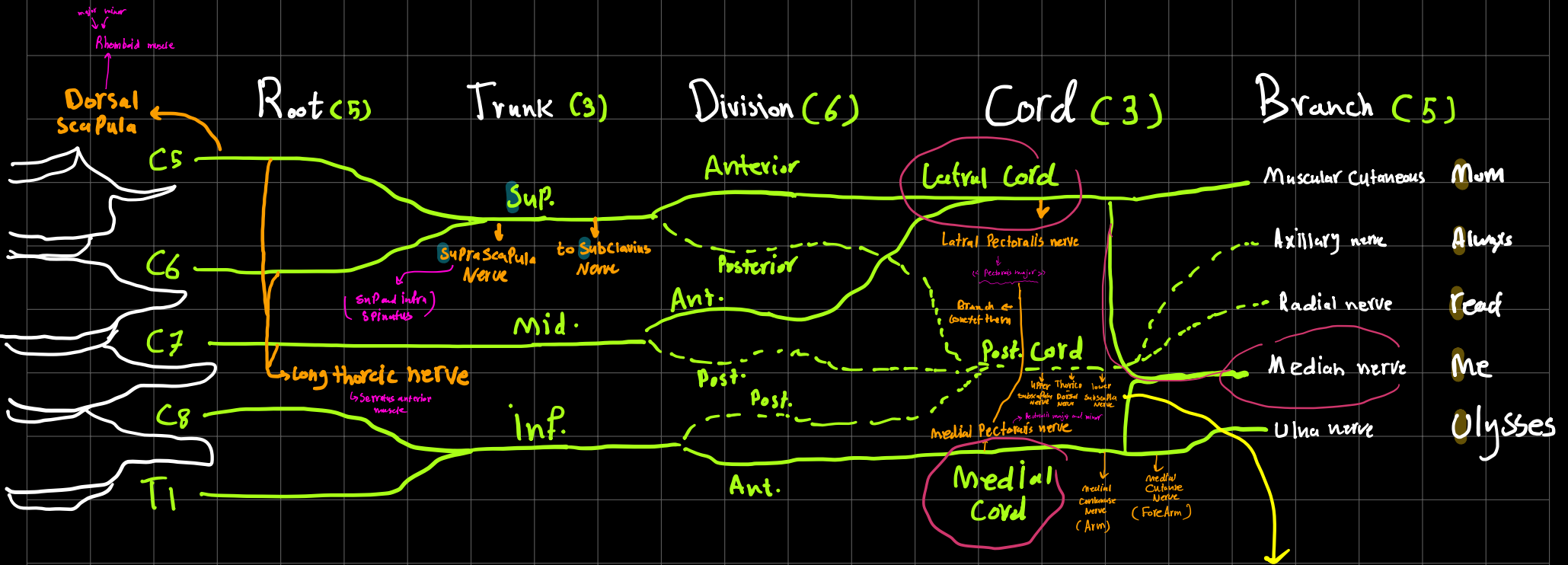

Posterior Cord Branches:

<< Ultra >>

- Upper subscapular
- Lower subscapular
- Thoracodorsal nerve
- Radial nerve
- Axillary nerve